

DAVIDE DE MARCO

MDCM

Dr. Davide De Marco is a fourth-year gastroenterology and hepatology resident at McGill University. He completed his medical school training at McGill University in 2020 and his Internal Medicine residency at McGill University in 2023. He has a wide range of clinical interests in gastroenterology including inflammatory bowel diseases and hepatology.



Affiliations:

Division of Gastroenterology and Hepatology, McGill University, Montreal, Quebec, Canada

AMINE BENMASSAOUD

MDCM, MSc, FRCPC

Dr. Amine Benmassaoud completed his medical training and specialty training in Gastroenterology at McGill University. He then pursued an advanced fellowship in hepatology at the Sheila Sherlock Liver Centre, Royal Free Hospital, London England thanks to the support of the Canadian Association for the Study of the Liver Clinical Fellowship award. He recently completed his Master's in Experimental Medicine at McGill University. He is currently an assistant professor of medicine, and member of the Division of Gastroenterology and Hepatology at McGill University Health Centre in Montreal. As an early career clinician-investigator, his special interest is the evaluation and management of portal hypertension.



Affiliations:

Division of Gastroenterology and Hepatology, McGill University, Montreal, Quebec, Canada

PRACTICAL APPROACH TO ABNORMAL LIVER ENZYMES IN PATIENTS WITH INFLAMMATORY BOWEL DISEASE

Introduction

Inflammatory Bowel Diseases (IBD) are chronic inflammatory conditions that can impact organ systems beyond the gastrointestinal tract. Extraintestinal manifestations (EIMs) of IBDs are common and can occur at any stage of the disease.¹ While EIMS most commonly involve the musculoskeletal system, up to 35% of individuals with IBD exhibit hepatobiliary involvement at some point during the course of their disease, often independently of disease activity.² Chronic hepatobiliary diseases are noted in 5% of patients with IBD.³ These diseases manifest with indicative symptoms, abnormal liver biochemistry tests, or radiological abnormalities. This review provides a comprehensive outline and approach to abnormal liver enzymes in individuals with IBD.

Approach to Liver Dysfunction in individuals with IBD

Liver biochemical tests are widely utilized to help diagnose and monitor liver damage or disease. These tests include alanine aminotransferase (ALT), aspartate aminotransferase (AST), alkaline phosphatase (ALP), and gamma-glutamyl transferase (GGT). ALT and AST are enzymes found throughout the body, including hepatocytes. Elevated levels of ALT and AST can be indicative of hepatocellular injury. ALP is an enzyme found in the intestine, bone, placenta, and liver. The hepatic origin of ALP is confirmed by elevated levels of GGT, which is indicative of cholestatic injury.⁴ Calculating the R-factor, defined as $(ALT \div \text{Upper Limit of Normal [ULN] ALT}) / (ALP \div \text{ULN ALP})$ with cutoff values defined in **Table 1**, can help determine the nature of the injury: hepatocellular, cholestatic, or mixed.⁵ Common causes of chronically abnormal liver enzymes are illustrated in **Figure 1**.⁴

R Factor		
<2	2-5	>5
Cholestatic	Mixed	Hepatocellular

Table 1. R Factor Thresholds; courtesy of Davide De Marco, MD and Amine Benmassaoud, MD”

The liver performs vital functions including producing certain products such as glucose, proteins (including albumin and coagulation factors), and fat, detoxifying blood (medications, drugs, pathogens), storing glycogen, handling bilirubin, regulating circulation, and converting thyroid hormones. Abnormalities in the liver’s vital functions are referred to as liver synthetic dysfunction. When assessing liver abnormalities in patients with IBD, it is important to consider the type of enzyme elevation, duration (acute [< 6 months] or chronic), timing (flare, surgery, new medication, or routine follow-up), presence of synthetic dysfunction (jaundice, coagulopathy,

encephalopathy), and degree of hepatic fibrosis. Assessing fibrosis can be achieved with non-invasive tools such as the Fibrosis-4 (Fib 4) score calculated using $(\text{Age} \times \text{AST}) / (\text{Platelets} \times \sqrt{\text{ALT}})$ defined in **Table 2** and elastography in outpatients without acute hepatic injury.⁶ All patients with elevated liver enzymes (ELEs) should

Fibrosis 4 Score (Fib-4)				
Significant Fibrosis Excluded	1.3*	Indeterminate	3.25	Advanced Fibrosis

Table 2. Fibrosis 4 (Fib-4) Score Thresholds ; courtesy of Davide De Marco, MD and Amine Benmassaoud, MD
* <2.0 in patients > 60 years old

undergo repeat testing.⁵ Initial assessment should review risk factors for viral diseases, metabolic syndrome, toxins, including drugs, medications, alcohol, and natural products, as well as associated systemic, auto immune, or genetic diseases. Subsequent evaluation will depend on the pattern of the ELE and evidence of synthetic dysfunction.⁵ Initial evaluation and management of patients with hepatocellular injury is outlined in **Figure 2** and cholestatic injury in **Figure 3**.⁵ In patients with IBD, most ELEs are transient and unrelated to IBD activity.^{7,8} Risk factors for ELEs include elevated body mass index, advanced age, and longer disease duration.^{7,8} ELEs hold prognostic significance in IBD, with an age-adjusted risk of death 4.8 times higher in patients with persistent ELEs.⁷

Non-alcoholic fatty liver disease

Non-alcoholic fatty liver disease (NAFLD), the most common liver disease in the general population, is equally prominent among patients with IBD. A meta-analysis was conducted to examine the prevalence of NAFLD among 7,640 patients with IBD. The findings indicated a prevalence of NAFLD among patients with IBD of 32% compared with 25.2% in the general population.⁹ The study went on to report that advanced hepatic fibrosis was seen in 10.3% of patients with IBD.⁹ In addition, obesity, diabetes, older age, prior surgical interventions for IBD, and longer disease duration were found to be important risk factors for NAFLD in this population.⁹ Exposure to certain hepatotoxic drugs, such as methotrexate and biologics, can alter the body’s metabolic state and increase the risk of NAFLD.^{9,10}

NAFLD is largely asymptomatic and is commonly identified incidentally in patients with IBD, although abnormal liver enzymes or decompensated cirrhosis may be present. Similar to IBD, NAFLD is associated with changes in the gut microbiome.^{9,10} Underlying inflammatory and surgical changes observed in IBD can also disrupt bile acid metabolism in the ileum, leading to decreased levels of

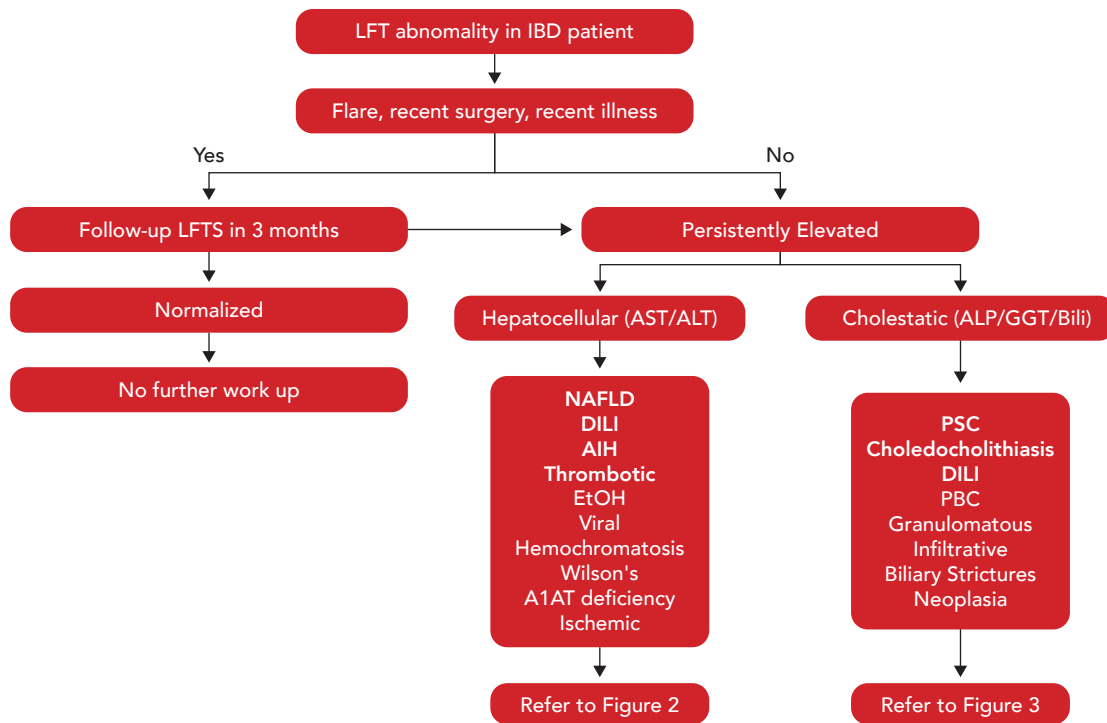

Figure 1. Simplified Approach to Liver Enzyme Abnormalities in IBD (Inflammatory Bowel Disease) Patients; courtesy of Davide De Marco, MD and Amine Benmassaoud, MD

A1AT: Alpha-1-antitrypsin, AIH: Autoimmune hepatitis, ALP: Alkaline Phosphatase, ALT: Alanine Transaminase, AST: Aspartate aminotransferase, DILI: Drug Induced Liver Injury, EtOH: Alcohol, GGT: Gamma-Glutamyl Transferase, NAFLD: Non-alcoholic Fatty Liver Disease, PBC: Primary Biliary Cholangitis, PSC: Primary Sclerosing Cholangitis. Adapted from 2017 AGA guidelines.

circulating fibroblast growth factor 19 (FGF 19), an important factor in lipid metabolism.^{9,11} In those identified incidentally, the first step is to obtain liver biochemistry tests, exclude co-contributing diseases, and establish the degree of hepatic fibrosis non-invasively using the Fib-4 or the NAFLD fibrosis score.¹² In patients with suspected significant hepatic fibrosis, confirmation by elastography and referral to hepatology should be considered. First line treatment for NAFLD is centred around diet, exercise, weight loss, and gaining control of metabolic co-morbidities.¹³ Screening becomes increasingly important because these patients are more likely to have concurrent extrahepatic disease, such as cardiovascular disease, emphasizing the importance of early identification and intervention.¹⁴

Primary Sclerosing Cholangitis

A systematic review that included 776,700 patients with IBD found the prevalence of primary sclerosing cholangitis (PSC) to be 2.16%, with a higher prevalence among individuals with ulcerative colitis (UC) than in those with Crohn's disease (CD) (OR 1.69, 95% CI 1.24-2.29).¹⁵ The prevalence of PSC may be underestimated among patients with IBD, as demonstrated by a study that assessed 322 patients who were screened with magnetic resonance cholangiopancreatography (MRCP), and found a prevalence of 7.5%.¹⁶ Conversely, studies have reported that 23-77% of patients with PSC have concomitant IBD.^{17,18} PSC is closely linked to disease severity. Patients with extensive UC were six times and patients with ileocolonic CD were four times more likely to develop PSC than their ileal counterparts.¹⁵ Moreover, a recent meta-analysis demonstrated a four-fold

increase in colon cancer amongst patients with PSC and UC compared to those with UC alone.¹⁹ The diagnosis of PSC is based on the presence of characteristic features such as biliary strictures, "beads on a string" appearance on MRCP, and exclusion of secondary causes.¹⁸ Histological confirmation is only necessary when small-duct PSC, with normal MRCP, is suspected.¹⁸ Patients can be asymptomatic or can experience fatigue, jaundice, pruritus, and even decompensated cirrhosis. There is no clear explanation for the relationship between PSC and IBD, though 3 candidate genes, *REL*, *IL2* and *CARD9*, are associated with both UC and PSC. Emerging research highlights the influential role of gut microbiota in the pathogenesis of PSC.²⁰ Treatment options for PSC remain limited. In addition, the efficacy of ursodiol (ursodeoxycholic acid) therapy remains uncertain. Liver transplantation is considered for those with decompensated cirrhosis or recurrent cholangitis, with a reported 5-year relapse rate of 20%.²¹ Given the strong association between PSC and malignancies, patients with PSC and IBD should undergo annual colonoscopy and abdominal imaging every 6 to 12 months, ideally with MRI Liver/MRCP, for surveillance of hepatobiliary malignancies.¹⁸

Autoimmune hepatitis

Patients with autoimmune hepatitis (AIH) and concurrent IBD demonstrate distinct characteristics, including younger age at onset, refractoriness to AIH treatment, higher rates of liver transplantation, and increased mortality.²² The diagnosis of AIH is based on evidence of hepatocellular injury, elevated IgG, positive results of serological markers, exclusion of other causes of ELEs, compatible histological abnormalities,

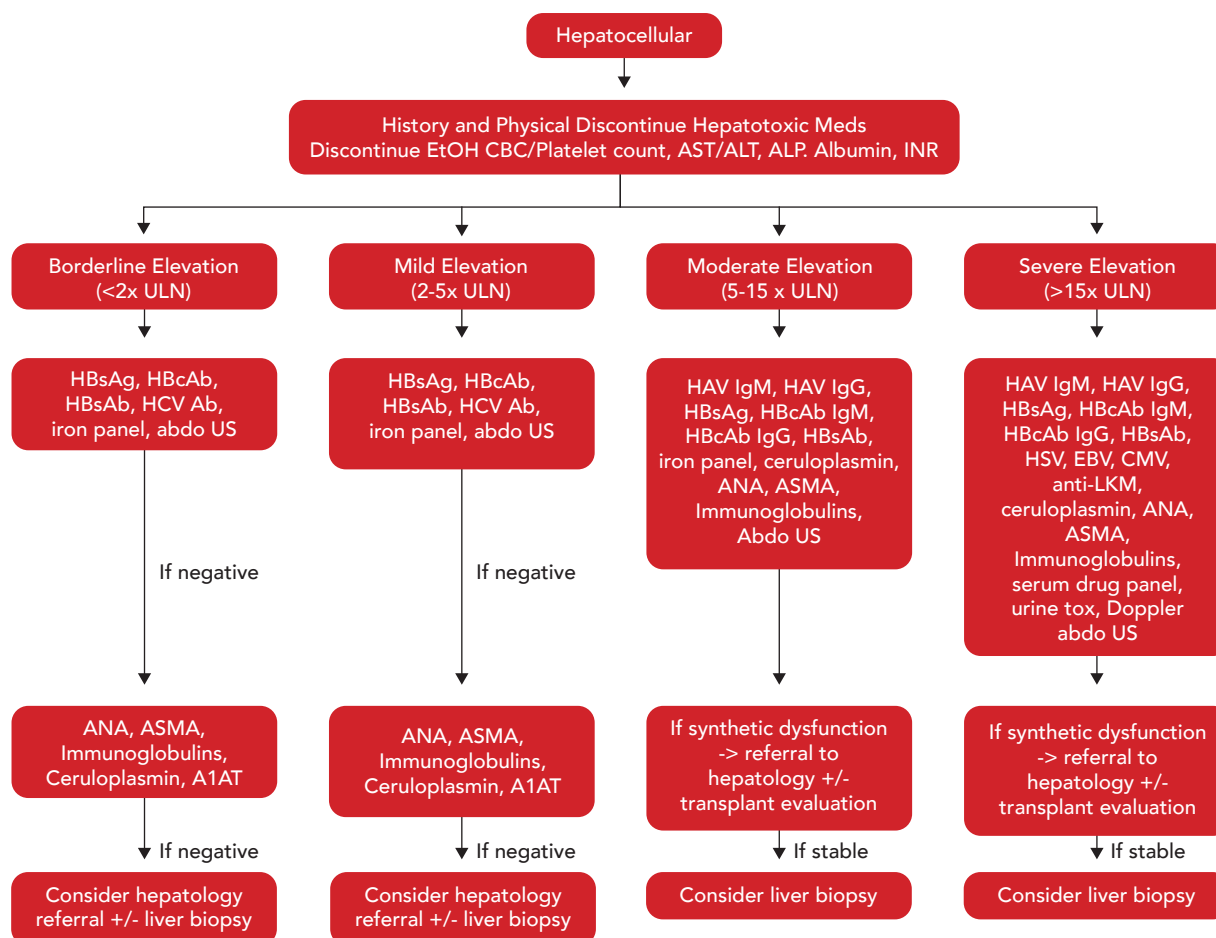

Figure 2. Approach to Patients with Hepatocellular Injury: Adapted from 2017 AGA guidelines⁵

A1AT: Alpha-1-antitrypsin, ALT: Alanine Transaminase, AMA: Antimitochondrial antibody, ANA: Antinuclear antibody, anti-LKM: anti-Liver-Kidney Microsomal, ASMA: Anti-smooth muscle antibody, AST: Aspartate aminotransferase, CMV: Cytomegalovirus, EBV: Epstein Barr Virus, EtOH: Alcohol, HAV: Hepatitis A Virus, HBcAb: Hepatitis B core antibody, HBsAb: Hepatitis B surface antibody, HBsAg: Hepatitis B surface antigen, HCV: Hepatitis C Virus, HSV: Herpes Simplex Virus, ULN: Upper Limit of Normal US: Ultrasound.

and response to therapy using validated scoring systems.^{23,24} Patients with AIH can experience a range of liver disease presentations, from asymptomatic hepatocellular injury to fulminant liver failure or decompensated cirrhosis. Overlap with AIH-PSC should be suspected in patients with AIH and pruritus, cholestatic injury, and typical bile duct abnormalities on imaging. Although no clear mechanism has been established, current evidence points to a key role for the composition of the gut microbiome in the inflammation that is seen in both AIH and IBD.^{22,23} Infliximab is also known to cause a specific drug induced liver injury (DILI) that can mimic AIH.²⁵ First line treatment for patients with AIH is glucocorticoids combined with a steroid sparing agent, such as azathioprine.²²

Portal Vein Thrombosis

Patients with IBD are in a hypercoagulable state and are 3.4 times more likely to develop venous thromboembolisms (VTE) than the general population, which further increases to 8.4 times during disease flares.²⁶ While portal vein thrombosis (PVT) is a rare complication of IBD, it is frequently observed in the post-operative period with a prevalence ranging from 39% to 45%.^{27,28} Patients with PVT can be identified incidentally during routine imaging,

or with abdominal pain and even mesenteric ischemia if mesenteric vessels are involved.²⁹ Diagnosis is established using doppler ultrasound or cross-sectional imaging with intravenous contrast. Management takes place in collaboration with thrombosis experts and includes anticoagulation therapy and, if no cause is identified, investigation for underlying thrombophilia and malignancy.³⁰

Cholelithiasis

The relationship of IBD with gallstones is well established. In a systematic review and meta-analysis of 53,543 patients with IBD, the prevalence of cholelithiasis was 2.16% compared with 0.78% in the general population.³¹ Further subgroup analysis revealed a prevalence of cholelithiasis of 1.84% in patients with UC, and 2.89% in patients with CD.³¹ This association is particularly pronounced in patients with CD following ileal resection or with ileal disease, because these conditions disrupt bile reabsorption and lead to the development of cholesterol-supersaturated bile. Another proposed mechanism to account for the presence of cholelithiasis involves the colonization of anaerobic bacteria in the ileum following ileal resection, which impairs mucosal absorption. Additionally, patients with IBD often experience reduced gallbladder motility

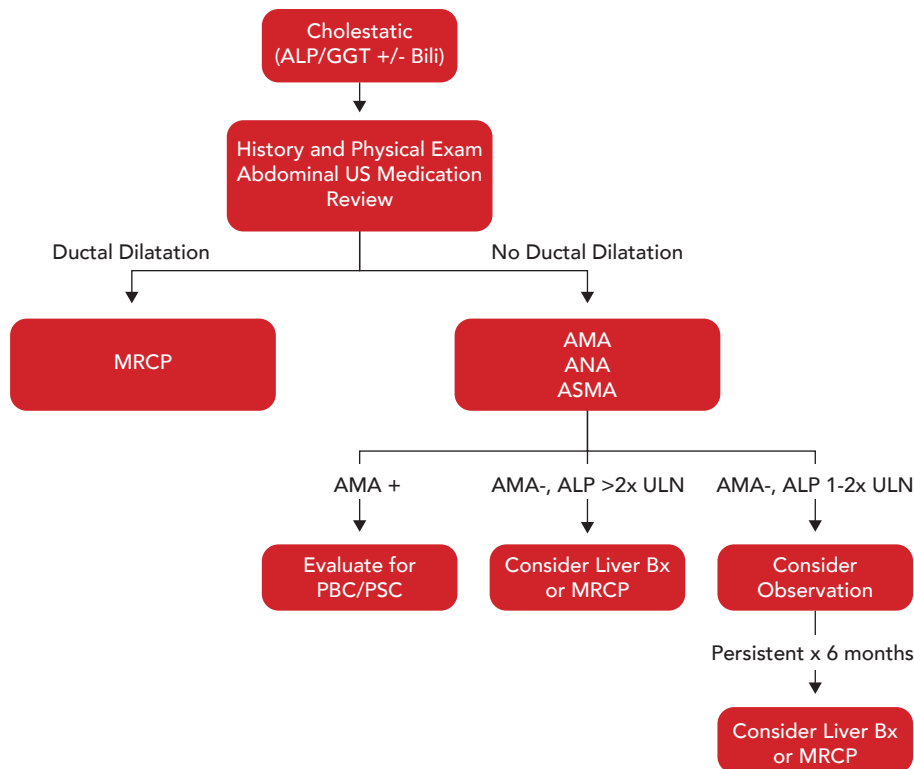

Figure 3. Approach to Patients with chronic Cholestatic Liver Enzymes: Adapted from 2017 AGA guidelines⁵

ALP: Alkaline Phosphatase, AMA: Antimitochondrial antibody, ANA: Antinuclear antibody, ASMA: Anti-Smooth Antibody, GGT: Gamma-Glutamyl Transferase, MRCP: Magnetic Resonance Cholangiopancreatography, PBC: Primary Biliary Cholangitis, PSC: Primary Sclerosing Cholangitis.

during prolonged fasting states, including total parenteral nutrition.^{32,33} Evaluation with abdominal ultrasound is needed in patients experiencing biliary-type pain, and for those with cholestatic liver injury. Among patients with IBD who develop cholelithiasis, approximately 20% are symptomatic and require surgical intervention.³³

Medication-related hepatotoxicity

Medications used to treat IBD are potentially hepatotoxic and can cause reactivation of viral hepatitis. All patients with IBD should undergo screening for hepatitis B surface antigen (HBsAg), hepatitis B antibody (HBsAb), and hepatitis B core antigen (HBcAg) before initiating treatment with immunosuppression therapies to prevent hepatitis B reactivation (HBVr). Those with negative serology test results should receive vaccination as recommended by the National Advisory Committee on Immunizations (NACI) and Canadian Association for the Study of the Liver (CASL) guidelines.³⁴

Those with HBcAg-positive findings, with or without the presence of HBsAg, should be referred to hepatology for expert opinion. Depending on the serology pattern, antiviral therapy might be required.³⁴⁻³⁶ Screening for hepatitis C antibodies should also be routinely obtained before biologic therapy.³⁷

DILI can occur within days to months and can be seen in hepatocellular, cholestatic or mixed patterns and range from asymptomatic to fulminant liver failure.³⁵ When DILI is suspected, physicians should exclude other potential

aetiologies and withdraw the offending agent. If the agent is not a well-known hepatotoxic medication, physicians may refer to LiverTox, a web-based compendium of DILI.^{38,39} In addition, validated scales such as the Roussel Uclaf Causality Assessment Method (RUCAM) can be used to quantitatively assess causality in suspected cases of DILI.⁴⁰ Commonly used medications in the treatment of IBD and their potential hepatotoxicity are described below.

Thiopurine therapy is a well known cause of DILI, which is reported to occur in 3.7 to 13.3% of patients, with adverse effects ranging from hepatocellular, cholestatic, or mixed hepatitis to vascular endothelial lesions such as nodular regenerative hyperplasia.⁴¹⁻⁴⁴ Thiopurine S-methyltransferase (TPMT) enzyme plays an important role in the metabolism of 6-methyl-mercaptopurine (6-MMP), which has been associated with hepatotoxicity when present at higher levels. ELEs usually occur in the first 3 months of therapy with thiopurines. These ELE are often asymptomatic; thus, liver enzymes should be regularly monitored.³⁵ After the occurrence of ELE, thiopurines can be restarted at a lower dose under close monitoring and after discussion with carefully selected patients.

Treatment with sulfasalazine and its therapeutically active derivative 5-Aminosalicylic Acid (5-ASA) is a rare cause of DILI with an incidence of 3.1 cases per million prescriptions and between 0% and 4% incidence of DILI respectively.^{35,45,46} DILI due to sulfasalazine can be identified as hepatocellular, cholestatic or mixed injury, and

by fever, rash, lymphadenopathy or hepatomegaly. The mechanism is likely related to a hypersensitivity reaction. Patients who experience a DILI to these medications should not be rechallenged.

Methotrexate therapy has well-known hepatotoxic effects. DILI as a result of methotrexate therapy can be identified as hepatocellular injury, which is mild and self-limiting. Chronic use of methotrexate can lead to hepatic steatosis, fibrosis, and cirrhosis. A meta-analysis that included patients with IBD reported an incidence of hepatotoxicity of 0.9 per 100 person-months, with a discontinuation rate of 0.8 per 100 person-months.⁴⁷ Patients treated with methotrexate should be screened every 2 weeks for the first 2 months and every 3 months thereafter.³⁵

The use of anti-TNF inhibitors, especially infliximab, can cause different types of liver injury which are often mild and transient. Infliximab also induces autoantibodies which can remain asymptomatic except in rare instances of a lupus-like syndrome or drug-induced AIH.³⁵ Adalimumab is less commonly associated with hepatotoxicity.³⁵

Biologic agents such as vedolizumab, ustekinumab, and tofacitinib, are uncommon causes of clinically apparent liver injury. ELEs are typically mild and transient. Persistent ELE might require drug discontinuation, though quite rare.^{35,48,49}

Conclusion

ELEs are often seen in patients with IBD at a higher prevalence than in the general population. These liver abnormalities may occur at any stage of their disease and can be either transient or persistent in nature. Being able to identify and diagnose these associations between ELEs and IBD early in their clinical course has important prognostic implications.

Correspondence:

Dr. Amine Benmassaoud,
Email: amine.benmassaoud@mcgill.ca

Financial Disclosures:

D. De Marco: None Declared
A. Benmassaoud: None Declared

References

- Rogler G, Singh A, Kavanaugh A, Rubin DT. Extraintestinal manifestations of inflammatory bowel disease: current concepts, treatment, and implications for disease management. *Gastroenterology*. 2021;161(4):1118-32. doi: 10.1053/j.gastro.2021.07.042
- Vavricka SR, Schoepfer A, Scharl M, Lakatos PL, Navarini A, Rogler G. Extraintestinal manifestations of inflammatory bowel disease. *Inflamm Bowel Dis*. 2015;21(8):1982-92. doi: 10.1097/MIB.0000000000000392
- Mendes FD, Levy C, Enders FB, Loftus EV Jr, Angulo P, Lindor KD. Abnormal hepatic biochemistries in patients with inflammatory bowel disease. *Am J Gastroenterol*. 2007;102(2):344-50. doi: 10.1111/j.1572-0241.2006.00947.x
- Kalas MA, Chavez L, Leon M, Taweessdt PT, Surani S. Abnormal liver enzymes: a review for clinicians. *World J Hepatol*. 2021;13(11):1688-98. doi: 10.4254/wjh.v13.i11.1688
- Kwo PY, Cohen SM, Lim JK. ACG Clinical Guideline: Evaluation of Abnormal Liver Chemistries. *Am J Gastroenterol*. 2017;112(1):18-35. doi: 10.1038/ajg.2016.517
- European Association for the Study of the Liver. EASL Clinical Practice Guidelines on non-invasive tests for evaluation of liver disease severity and prognosis—2021 update. *J Hepatol*. 2021;75(3):659-89. doi: 10.1016/j.jhep.2021.05.025
- Cheng YW, McLean R, Sewell JL, Huang CY, Khalili M. Inflammatory bowel disease type influences development of elevated liver enzymes. *JGH Open*. 2022;6(12):846-53. doi: 10.1002/jgh3.12831
- Cappello M, Randazzo C, Bravatà I, Licata A, Peralta S, Craxi A, et al. Liver function test abnormalities in patients with inflammatory bowel diseases: a hospital-based survey. *Clin Med Insights Gastroenterol*. 2014;7:25-31. doi: 10.4137/CGast.S13125.
- Lin A, Roth H, Anyane-Yeboah A, Rubin DT, Paul S. Prevalence of nonalcoholic fatty liver disease in patients with inflammatory bowel disease: a systematic review and meta-analysis. *Inflamm Bowel Dis*. 2020;27(6):947-55. doi: 10.1093/ibd/izaa189
- Bessissow T, Le NH, Rollet K, Afif W, Bitton A, Sebastiani G. Incidence and predictors of nonalcoholic fatty liver disease by serum biomarkers in patients with inflammatory bowel disease. *Inflamm Bowel Dis*. 2016;22(8):1937-44. doi: 10.1097/MIB.0000000000000832
- Mancina RM, Spagnuolo R, Milano M, Brogneri S, Morrone A, Cosco C, et al. PNPLA3 148M carriers with inflammatory bowel diseases have higher susceptibility to hepatic steatosis and higher liver enzymes. *Inflamm Bowel Dis*. 2016;22(1):134-40. doi: 10.1097/MIB.0000000000000569
- Newsome PN, Cramb R, Davison SM, Dillon JF, Foulerton M, Godfrey EM, et al. Guidelines on the management of abnormal liver blood tests. *Gut*. 2018;67(1):6-19. doi: 10.1136/gutjnl-2017-314924
- Rinella ME, Neuschwander-Tetri BA, Siddiqui MS, Abdelmalek MF, Caldwell S, Barb D, et al. AASLD Practice Guidance on the clinical assessment and management of nonalcoholic fatty liver disease. *Hepatology*. 2023;77(5):1797-835. doi: 10.1097/HEP.0000000000000323
- Saroli Palumbo C, Restellini S, Chao C-Y, Aruljothy A, Lemieux C, Wild G, et al. Screening for nonalcoholic fatty liver disease in inflammatory bowel diseases: a cohort study using transient elastography. *Inflamm Bowel Dis*. 2018;25(1):124-33. doi: 10.1093/ibd/izy200
- Barberio B, Massimi D, Cazzagon N, Zingone F, Ford AC, Savarino EV. Prevalence of primary sclerosing cholangitis in patients with inflammatory bowel disease: a systematic review and meta-analysis. *Gastroenterology*. 2021;161(6):1865-77. doi: 10.1053/j.gastro.2021.08.032
- Lunder AK, Hov JR, Borthne A, Gleditsch J, Johannesen G, Tveit K, et al. Prevalence of sclerosing cholangitis detected by magnetic resonance cholangiography in patients with long-term inflammatory bowel disease. *Gastroenterology*. 2016;151(4):660-9. e4. doi: 10.1053/j.gastro.2016.06.021
- Saich R, Chapman R. Primary sclerosing cholangitis, autoimmune hepatitis and overlap syndromes in inflammatory bowel disease. *World J Gastroenterol*. 2008;14(3):331-7. doi: 10.3748/wjg.14.331
- Bowlus CL, Arrivé L, Bergquist A, Deneau M, Forman L, Ilyas SI, et al. AASLD practice guidance on primary sclerosing cholangitis and cholangiocarcinoma. *Hepatology*. 2023;77(2):659-702. doi: 10.1002/hep.32771
- Soetikno RM, Lin OS, Heidenreich PA, Young HS, Blackstone MO. Increased risk of colorectal neoplasia in patients with primary sclerosing cholangitis and ulcerative colitis: a meta-analysis. *Gastrointest Endosc*. 2002;56(1):48-54. doi: 10.1067/mge.2002.125367
- Janse M, Lamberts LE, Franke L, Raychaudhuri S, Ellinghaus E, Muri Boberg K, et al. Three ulcerative colitis susceptibility loci are associated with primary sclerosing cholangitis and indicate a role for IL2, REL, and CARD9. *Hepatology*. 2011;53(6):1977-85. doi: 10.1002/hep.24307
- European Association for the Study of the Liver. EASL Clinical Practice Guidelines on sclerosing cholangitis. *J Hepatol*. 2022;77(3):761-806. doi: 10.1016/j.jhep.2022.05.011
- DeFilippis EM, Kumar S. Clinical presentation and outcomes of autoimmune hepatitis in inflammatory bowel disease. *Dig Dis Sci*. 2015;60(10):2873-80. doi: 10.1007/s10620-015-3699-4
- Mack CL, Adams D, Assis DN, Kerkar N, Manns MP, Mayo MJ, et al. Diagnosis and management of autoimmune hepatitis in adults and children: 2019 Practice Guidance and Guidelines From the American Association for the Study of Liver Diseases. *Hepatology*. 2020;72(2):671-722. doi: 10.1002/hep.31065
- Hennes EM, Zeniya M, Czaja AJ, Parés A, Dalekos GN, Krawitt EL, et al. Simplified criteria for the diagnosis of autoimmune hepatitis. *Hepatology*. 2008;48(1):169-76. doi: 10.1002/hep.22322
- Colina F, Molero A, Casís B, Martínez-Montiel P. Infliximab-related hepatitis: a case study and literature review. *Dig Dis Sci*. 2013;58:3362-7. doi: 10.1007/s10620-013-2698-6
- Grainge MJ, West J, Card TR. Venous thromboembolism during active disease and remission in inflammatory bowel disease: a cohort study. *Lancet*. 2010;375(9715):657-63. doi: 10.1016/S0140-6736(09)61963-2
- Gizard E, Ford AC, Bronowicki J-P, Peyrin-Biroulet L. Systematic review: the epidemiology of the hepatobiliary manifestations in patients with inflammatory bowel disease. *Aliment Pharmacol Ther*. 2014;40(1):3-15. doi: 10.1111/apt.12794

28. Naymagon L, Tremblay D, Zubizarreta N, Moshier E, Naymagon S, Mascarenhas J, et al. The natural history, treatments, and outcomes of portal vein thrombosis in patients with inflammatory bowel disease. *Inflamm Bowel Dis*. 2021;27(2):215-23. doi: 10.1093/ibd/izaa053
29. Benmassaoud A, AlRubaiy L, Yu D, Chowdary P, Sekhar M, Parikh P, et al. A stepwise thrombolysis regimen in the management of acute portal vein thrombosis in patients with evidence of intestinal ischaemia. *Aliment Pharmacol Ther*. 2019;50(9):1049-58. doi: 10.1111/apt.15479
30. European Association for the Study of the Liver. EASL Clinical Practice Guidelines: Vascular diseases of the liver. *J Hepatol*. 2016;64(1):179-202.
31. Baig MM, Irfan SA, Sumbal A, Sumbal R, Kumar S, Ahmad J, et al. Prevalence of gallstones in ulcerative colitis and crohn's disease: a systematic review and meta-analysis. *Cureus*. 2022;14(6):e26121. doi: 10.7759/cureus.26121
32. Restellini S, Chazouillères O, Frossard J-L. Hepatic manifestations of inflammatory bowel diseases. *Liver Int*. 2017;37(4):475-89. doi: 10.1111/liv.13265
33. Zhang FM, Xu CF, Shan GD, Chen HT, Xu GQ. Is gallstone disease associated with inflammatory bowel diseases? A meta-analysis. *J Dig Dis*. 2015 Nov;16(11):634-41. doi: 10.1111/1751-2980
34. Coffin CS, Fung SK, Alvarez F, Cooper CL, Doucette KE, Fournier C, et al. Management of hepatitis B virus infection: 2018 Guidelines from the Canadian Association for the Study of Liver Disease and Association of Medical Microbiology and Infectious Disease Canada. *Can Liver J*. 2018;1(4):156-217. doi: 10.3138/canlivj.2018-0008
35. Núñez F P, Quera R, Bay C, Castro F, Mezzano G. Drug-induced liver injury used in the treatment of inflammatory bowel disease. *J Crohns Colitis*. 2022;16(7):1168-76. doi: 10.1093/ecco-jcc/jjac013
36. Perrillo RP, Gish R, Falck-Ytter YT. American Gastroenterological Association Institute technical review on prevention and treatment of hepatitis B virus reactivation during immunosuppressive drug therapy. *Gastroenterology*. 2015;148(1):221-44. e3. doi: 10.1053/j.gastro.2014.10.038.
37. Rahier J-F, Ben-Horin S, Chowers Y, Conlon C, De Munter P, D'Haens G, et al. European evidence-based Consensus on the prevention, diagnosis and management of opportunistic infections in inflammatory bowel disease. *J Crohns Colitis*. 2009;3(2):47-91. doi: 10.1016/j.crohns.2009.02.010
38. European Association for the Study of the Liver. EASL Clinical Practice Guidelines: drug-induced liver injury. *J Hepatol*. 2019;70(6):1222-61. doi: 10.1016/j.jhep.2019.02.014
39. Hoofnagle JH. LiverTox: a website on drug-induced liver injury. In: Kaplowitz N, DeLeve LD, editors. *Drug-induced liver disease* 3rd ed. Elsevier; 2013. p. 725-32.
40. Danan G, Teschke R. RUCAM in drug and herb induced liver injury: the update. *Int J Mol Sci*. 2015;17(1):14. doi: 10.3390/ijms17010014
41. Chaparro M, Ordás I, Cabré E, Garcia-Sanchez V, Bastida G, Peñalva M, et al. Safety of thiopurine therapy in inflammatory bowel disease: long-term follow-up study of 3931 patients. *Inflamm Bowel Dis*. 2013;19(7):1404-10. doi: 10.1097/MIB.0b013e318281f28f.
42. Tominaga K, Sugaya T, Tanaka T, Kanazawa M, Iijima M, Irisawa A. Thiopurines: recent topics and their role in the treatment of inflammatory bowel diseases. *Front Pharmacol*. 2021;11:582291. doi: 10.3389/fphar.2020.582291
43. Gisbert JP, González-Lama Y, Maté J. Thiopurine-induced liver injury in patients with inflammatory bowel disease: a systematic review. *Am J Gastroenterol*. 2007;102(7):1518-27. doi: 10.1111/j.1572-0241.2007.01187.x
44. Benmassaoud A, Xie X, AlYafi M, Theoret Y, Bitton A, Afif W, et al. Thiopurines in the management of Crohn's disease: safety and efficacy profile in patients with normal TPMT activity-a retrospective study. *Can J Gastroenterol Hepatol*. 2016;2016:1034834. doi: 10.1155/2016/1034834
45. Feagan BG, Chande N, MacDonald JK. Are there any differences in the efficacy and safety of different formulations of Oral 5-ASA used for induction and maintenance of remission in ulcerative colitis? evidence from cochrane reviews. *Inflamm bowel dis*. 2013;19(9):2031-40. doi: 10.1097/MIB.0b013e3182920108
46. Torres J, Bonovas S, Doherty G, Kucharzik T, Gisbert JP, Raine T, et al. ECCO Guidelines on Therapeutics in Crohn's Disease: medical treatment. *J Crohns Colitis*. 2020;14(1):4-22. doi: 10.1093/ecco-jcc/jjz180
47. Saibeni S, Bollani S, Losco A, Michielan A, Sostegni R, Devani M, et al. The use of methotrexate for treatment of inflammatory bowel disease in clinical practice. *Dig Liver Dis*. 2012;44(2):123-7. doi: 10.1016/j.dld.2011.09.015
48. De Marco D, Bessissow T, Marcus V, Benmassaoud A. Vedolizumab-associated hypereosinophilia and hepatotoxicity. *ACG Case Rep J*. 2022;9(11):e00905. doi: 10.14309/crj.0000000000000905
49. D'Amico F, Parigi TL, Fiorino G, Peyrin-Biroulet L, Danese S. Tofacitinib in the treatment of ulcerative colitis: efficacy and safety from clinical trials to real-world experience. *Therap Adv Gastroenterol*. 2019;12:1756284819848631. doi: 10.1177/1756284819848631